



# CLASSICAL HODGKIN LYMPHOMA IN PATHOLOGICAL ANATOMY DEPARTMENT AT EDGARDO REBAGLIATI MARTINS NATIONAL HOSPITAL DURING 2015 TO 2019

LINFOMA HODGKIN CLÁSICO EN EL DEPARTAMENTO DE ANATOMÍA PATOLÓGICA DEL HOSPITAL NACIONAL EDGARDO REBAGLIATI MARTINS DURANTE LOS AÑOS 2015 A 2019

María del Pilar Quiñones Ávila<sup>1,c</sup>, Eugenio Américo Palomino Portilla<sup>1,b,c</sup>,  
Herbert Alejandro Yábar Berrocal<sup>1,a,b,c</sup>

## ABSTRACT

**Introduction:** Hodgkin lymphomas are B-cell lymphoid neoplasms, histologically characterized by a predominantly mixed inflammatory cellular context and few Hodgkin / Reed-Sternberg neoplastic cells. Classic Hodgkin Lymphoma (CLL) accounts for 10% of all lymphoma cases and 85% of all Hodgkin Lymphomas. According to the current classification of the World Health Organization, LHC is divided into 4 variants: Nodular Sclerosis (ND), Mixed Cellularity (CM), Rich in Lymphocytes (RL) and Lymphocytic Depletion (DL). **Objectives:** In this study we review all cases of Classic Hodgkin Lymphoma in the Pathological Anatomy Department of the Edgardo Rebagliati Martins National Hospital during the years 2015 to 2019, to determine the most frequent variant, the incidence in terms of age and sex, phenotypic characteristics and relationship with the Epstein Barr Virus (EBV). **Methods:** A retrospective descriptive study of the casuistry of Classic Hodgkin Lymphoma in its 4 clinical-pathological variants was carried out in the Department of Anatomic Pathology Department of the Edgardo Rebagliati Martins National Hospital during the years 2015 to 2019. 72 patients with the diagnosis of Classic Hodgkin Lymphoma were identified, of which only 64 were selected for the study. Exclusion criteria were the absence of confirmatory immunohistochemical tests and cases of recurrence. **Results:** It was observed that the most frequent variant corresponded to Nodular Sclerosis with 34 cases (53.12%) and the least frequent to the Lymphocyte-Rich variant with 2 cases (3.12%). Likewise, a predominance in males was observed with 42 cases, 20 of them with Nodular Sclerosis and 14 not classifiable, as the most frequent variants, and a higher incidence between 41 and 50 years of age, without detecting the referred bimodal peak. in international literature. The most common immunohistochemical profile of Hodgkin / Reed-Sternberg cells is CD15 and CD30 positive, with CD45 negative. EBV was present in 36% of the cases carried out and is more frequent in the Mixed Cellularity and Lymphocytic Depletion varieties. **Conclusions:** Classic Hodgkin Lymphoma is a group of lymphoid neoplasms with defined clinical, histological and phenotypic characteristics. It is more common in men between 41 and 50 years old. For a proper diagnosis, complete clinical information and a good biopsy, preferably excisional, is required. The Nodular Sclerosis variant is the most frequent and the Lymphocyte-Rich variant the least frequent. Hodgkin / Reed-Sternberg cells are usually positive for CD15 and CD30 and negative for CD45. The faint positivity of Pax-5 allows it to be differentiated from B-Cell Non-Hodgkin Lymphomas. EBV is more frequent in the Mixed Cellularity and Lymphocytic Depletion variants.

**Key words:** Classic Hodgkin Lymphoma; Nodular Sclerosis; Mixed Cellularity; Lymphocyte Rich; Lymphocytic Depletion; Epstein Barr virus; immunohistochemistry (source: MeSH NLM).

## RESUMEN

**Introducción:** Los Linfomas Hodgkin son neoplasias linfoides de células B, caracterizadas histológicamente por un contexto celular inflamatorio mixto mayoritario y escasas células neoplásicas de Hodgkin/ Reed- Sternberg. El Linfoma Hodgkin Clásico (LHC) representa el 10% de todos los casos de linfoma y el 85% de todos los Linfomas Hodgkin. De acuerdo con la vigente clasificación de la Organización Mundial de la Salud, el LHC se divide en 4 variantes: Esclerosis Nodular (EN), Celularidad Mixta (CM), Rico en Linfocitos (RL) y Depleción Linfocítica (DL). **Objetivos:** En este estudio revisamos todos los casos de Linfoma Hodgkin Clásico en el Departamento de Anatomía Patológica del Hospital Nacional Edgardo Rebagliati Martins durante los años 2015 a 2019, para determinar la variante más frecuente, la incidencia en cuanto a edad y sexo, características fenotípicas y relación con el Epstein Barr Virus (EBV). **Métodos:** Se realizó un estudio descriptivo retrospectivo de la casuística de Linfoma Hodgkin Clásico en sus 4 variantes clínico - patológicas en el Departamento de Anatomía Patológica del Hospital Nacional Edgardo Rebagliati Martins durante los años 2015 a 2019. Se identificaron 72 pacientes con el diagnóstico de Linfoma Hodgkin Clásico, de los cuales únicamente se seleccionaron para el estudio 64. Los criterios de exclusión fueron la ausencia de pruebas de inmunohistoquímica confirmatorias y los casos de recidiva. **Resultados:** Se observó que la variante más frecuente correspondió a Esclerosis Nodular con 34 casos (53,12%) y la menos frecuente a la variante Rica en Linfocitos con 2 casos (3,12%). Así mismo se observó una predominancia en el sexo masculino con 42 casos, 20 de ellos con Esclerosis Nodular y 14 no clasificables, como las variantes más frecuentes, y una mayor incidencia entre los 41 y 50 años de edad, sin detectarse el pico bimodal referido en la literatura internacional. El perfil inmunohistoquímico más frecuente de las células Hodgkin/ Reed- Sternberg es CD15 y CD30 positivo, con CD45 negativo. El EBV estuvo presente en el 36% de los casos realizados y es más frecuente en las variantes Celularidad Mixta y Depleción Linfocítica. **Conclusión:** El Linfoma Hodgkin Clásico es un grupo de neoplasias linfoides con características clínicas, histológicas y fenotípicas definidas. Es más frecuente en varones entre 41 y 50 años. Para un adecuado diagnóstico se requiere una completa información clínica y una buena biopsia, de preferencia excisional. La variante Esclerosis Nodular es la más frecuente y la Rica en Linfocitos la menos frecuente. Las células Hodgkin/ Reed- Sternberg suelen ser positivas para CD15 y CD30 y negativas para CD45. La positividad tenue del Pax-5 permite diferenciarlo de Linfomas no Hodgkin de Células B. El EBV es más frecuente en las variantes Celularidad Mixta y Depleción Linfocítica.

**Palabras clave:** Linfoma Hodgkin Clásico; Esclerosis Nodular; Celularidad Mixta; Rico en Linfocitos; Depleción Linfocítica; Epstein Barr virus; inmunohistoquímica (fuente: DeCS BIREME).

<sup>1</sup> Servicio de Patología Quirúrgica, Departamento de Anatomía Patológica del Hospital Nacional Edgardo Rebagliati Martins, Lima-Perú.

<sup>a</sup> Degree of Doctor, <sup>b</sup> Degree of Magister, <sup>c</sup> Specialty of Pathological Anatomy.

**Cite as:** María del Pilar Quiñones Ávila, Eugenio Américo Palomino Portilla, Herbert Alejandro Yábar Berrocal. Classical hodgkin lymphoma in pathological anatomy department at edgardo rebagliati martins national hospital during 2015 to 2019. Rev. Fac. Med. Hum. Junio 2021; 21(3):502-509. DOI 10.25176/RFMH.v21i3.3949

Journal home page: <http://revistas.urp.edu.pe/index.php/RFMH>

Article published by the Magazine of the Faculty of Human Medicine of the Ricardo Palma University. It is an open access article, distributed under the terms of the Creative Commons License: Creative Commons Attribution 4.0 International, CC BY 4.0 (<https://creativecommons.org/licenses/by/4.0/>), that allows non-commercial use, distribution and reproduction in any medium, provided that the original work is duly cited. For commercial use, please contact [revista.medicina@urp.pe](mailto:revista.medicina@urp.pe)





## INTRODUCTION

Lymphomas are a group of hematopoietic neoplasms of which Hodgkin Lymphoma corresponds to a family of lymphomas with unique characteristics. The first reports of this kind were performed by Thomas Hodgkin in 1832, however, it was until 1865 that Samuel Wilks, with the acknowledgment of new cases and Hodgkin's work, coined the term "Hodgkin's Disease" in honor of its discoverer, a name used for over a century and currently termed Hodgkin Lymphoma, according to the current World Health Organization classification for Lymphohematopoietic Neoplasms<sup>(1)</sup>.

Hodgkin Lymphomas are divided into 2 large groups, quite different from each other from the biological, morphological, and phenotypical point of view: Classical Hodgkin Lymphoma and Nodular Lymphocyte-Predominant Hodgkin Lymphoma. The first, reason of our review, is a B-cell derived monoclonal lymphoid neoplasm and represents approximately 85% of all Hodgkin Lymphomas<sup>(7)</sup>. It is subdivided into 4 types: Nodular Sclerosing (NS), Mixed Cellularity (MC), Lymphocyte-Rich (LR), and Lymphocyte-Depleted (LD) 1, each one with its individual characteristics and that, in common, they are mainly composed of inflammatory cells, made up of T cells, B cells, histiocytes, plasma cells, neutrophils, eosinophils and mastocytes<sup>(13)</sup> and in a lesser degree made up of neoplastic cells, called Hodgkin - Reed Sternberg (HRS) cells, same which can adopt particular morphologies depending on the histological subtype, among which are lacunar cells from NS. Furthermore, the classic mononuclear Hodgkin cells, Reed-Sternberg cells that can be binucleated (owl's eye appearance) or multinucleated and mummified cells, observed with greater frequency in the other three types<sup>(2,12)</sup>.

It is important to emphasize that the specimen's morphological and structural evaluation is fundamental to establish an adequate diagnosis, and, in this sense, the sample characteristics may or may not favor this diagnosis. When the organ that is evaluated is a complete lymph node, it is possible to determine if the neoplastic process is intrafollicular, which leans towards Nodular Sclerosing or the Lymphocyte-Rich types, while if it is interfollicular, it is most likely a Mixed Cellularity type. For a long time, Nodular Sclerosing was classified based on the relative proportion of neoplastic cells (lacunar), grade 2 corresponding to the syncytial type, when numerous lacunar cells formed compact

groups without inflammatory cells among them. However, the more frequent worldwide use of core biopsies and therapeutic protocols have made this unnecessary for the routine clinical diagnosis<sup>(14)</sup>. In that respect, it has been proposed that the syncytial type is associated with a more aggressive clinical course, however, more research is required to determine its use in clinical practice<sup>(15)</sup>. Regarding its phenotypical expression, it is also characteristic. The HRS cells are CD15 and CD30 positive and CD45 negative. However, the expert recommendations suggest that the initial panel should include: CD3, CD15, CD20, CD30 and Pax53,10. When discordant patterns are detected, it is necessary to broaden the study with antibodies more specific to each cell line and exclude probable differential diagnosis. In our experience, CD45 is also included in the initial panel given that its negativity guides the diagnosis of Classical Hodgkin Lymphoma.

On the other hand, since the first reported cases, it was suspected that an infectious agent could be involved in the development of Hodgkin Lymphoma. The presence of HRS cell with a prominent nucleolus and perinuclear halo suggests a viral influence. Diverse studies in patients with Hodgkin's Lymphoma showed elevated concentrations of Epstein Barr Virus (EBV) antibodies, especially anti EBNA-24. In 1987, Weiss et al. detected EBV DNA in Hodgkin Lymphoma samples and, later in 1993, Armstrong et al. were able to demonstrate through in-situ hybridization techniques, the presence of EBER (Epstein Barr-encoded RNA) in the majority of HRS cells in approximately 50% of Classical Hodgkin Lymphoma cases and, in addition, they express the proteins coded by LMP-1, LMP-2<sup>a</sup> y EBNA-1 genes, a latent viral infection expression pattern<sup>(5)</sup>. In the remaining 50% in which EBV presence was not shown, IkBl gene mutations have been found, a protein complex that controls DNA transcription and is implicated in the cellular response against stress, cytokines, among others. However, these mutations are not found in all patients<sup>(5)</sup>. Presently, it is known that 9p24.1 chromosome mutations are present in the vast majority of Classical Hodgkin Lymphoma cases, whether it is gaining copies, amplification or polysomes, with amplification being most frequent in advanced stages and all directly related to overexpression of the PD-L1 y PD-L2 proteins<sup>(6)</sup>.

In international literature, not many publications exist regarding Classical Hodgkin Lymphoma in Peru. One of the first articles by Peruvian authors dated 1966, published in the indexed journal Cancer



Research by doctors Andrés Solidoro, César Guzmán journal in 1973 and Alfonso Chang, and following the emblematic work of Dr. Pedro F. Albújar, with cases compiled from 2 national hospitals in the city of Trujillo, published in the Cancer. We consider it important to make the caseload of our hospital known and compare it to other series of cases.

## METHODS

A retrospective descriptive study about the caseload of Classical Hodgkin Lymphoma and its 4 clinical-pathological types was performed in the Pathological Anatomy Department at Edgardo Rebagliati Martins National Hospital during 2015 and 2019. 72 patients were identified with Classical Hodgkin Lymphoma diagnosis, of which only 64 were selected for the study. The exclusion criteria were the absence of confirmatory immunohistochemistry test and relapse cases.

We must emphasize that the majority of cases corresponded to outpatient film evaluation (33 cases), mainly incisional or core biopsies. While inpatient cases (31), were 18 excisional, 7 incisional, 5 core biopsies and 1 endoscopic.

The variables that were considered were the

histological type according to patient age and gender.

All the cases were evaluated with histological sections stained with hematoxylin-eosin and the immunohistochemical tests were performed with a Ventana automated system. The reactants and antibodies used were from the Ventana brand: CD3, CD15, CD20, CD30, CD45, Pax-5 and EBV LMP-1, all prediluted antibodies ready to use.

We proceeded to register the information in an Excel spreadsheet.

The work did not require approval by the institution nor informed patient consent, given that patient names, biopsy number and any information that violates personal rights is kept in complete reservation. This work is descriptive and retrospective.

## RESULTS

Of the 64 valid cases, 34 correspond to Nodular Sclerosing, 8 Mixed Cellularity, 3 Lymphocyte-Depleted, and 2 Lymphocyte-Rich types. 17 cases were considered as non-classifiable, given that they presented histological characteristics of more than one type (Graphic 1).



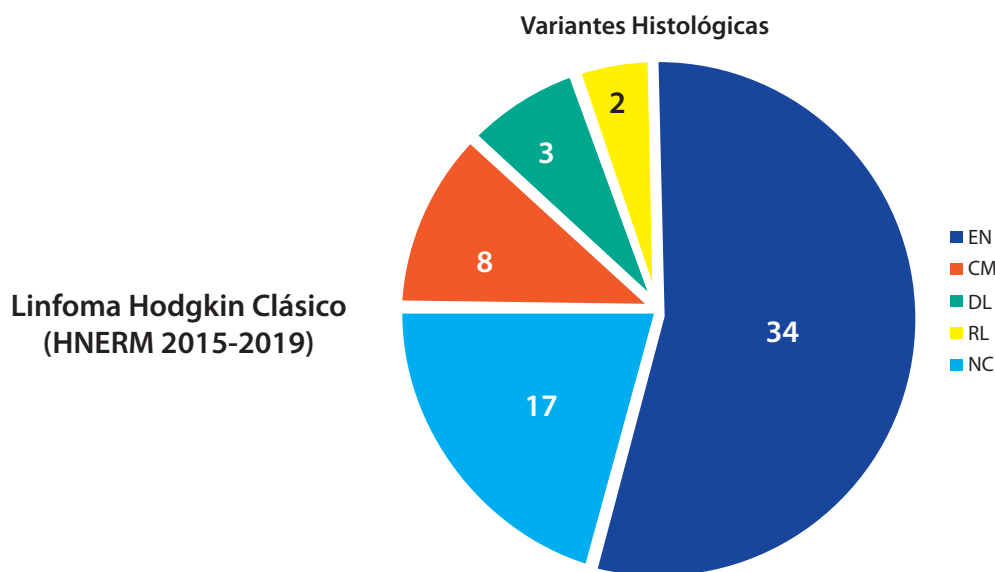

**Graphic 1.** Histological Types of Classical Hodgkin Lymphoma.



With respect to gender, we found a clear the female gender (Table 1). predominance in males, with 42 cases, versus 22 in

**Table 1.** Distribution of Classical Hodgkin Lymphoma cases by age group and gender

Age (years)	N° cases	Percentage	Masculine	Femenine
0-10	5	7.81	3	2
11-20	12	18.75	7	5
21-30	4	6.25	2	2
31-40	7	10.94	6	1
41-50	14	21.88	8	6
51-60	4	6.25	2	2
61-70	5	7.81	5	0
71-80	10	15.62	7	3
81-90	3	4.69	2	1
<b>Total</b>	<b>64</b>	<b>100</b>	<b>42</b>	<b>22</b>

However, when we analyze the pediatric population (under 14 years of age), a gender predominance does not exist, and it is in the adolescent population (between 14 and 17 years of age) that we begin to observe a male gender predominance. On the other hand, the characteristic presentation of the bimodal

peak in age groups was not observed in our patients, with a greater incidence among 41 to 50 years of age with 14 cases, 8 male and 6 female. After this group, we can observe 2 groups under 12 cases between 11 and 20 years of age and another with 10 cases between 71 and 80 years of age (Graphic 2).

ORIGINAL PAPER



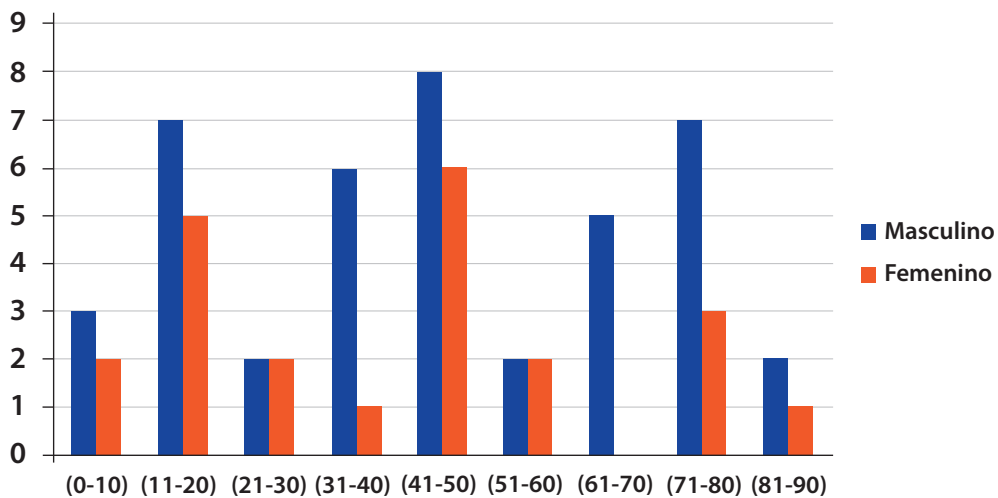

**Graphic 2.** Cases by age group.

We also observed that in males the Nodular Sclerosing type was more frequent, followed by Non-classifiable and Lymphocyte-Depleted types.

While in the Mixed Cellularity and Lymphocyte-Rich types, the number of cases were similar for males and females (Graphic 3).



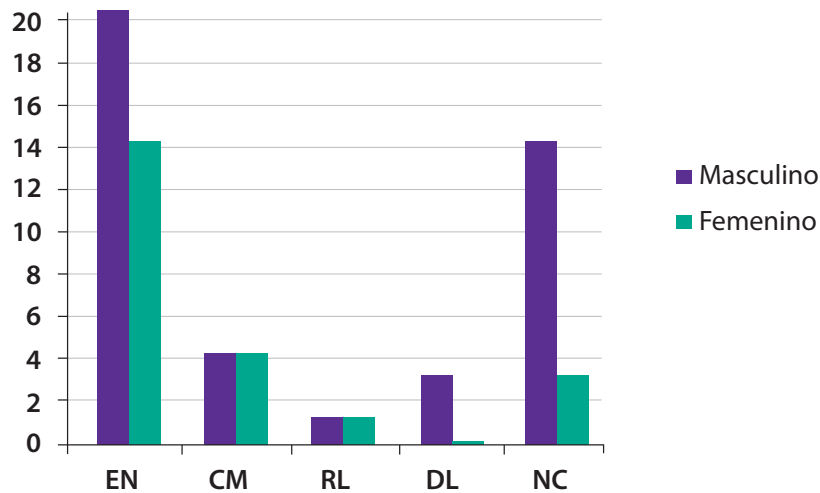

**Graphic 3.** Histological types according to gender

Regarding phenotypic expression of HRS cells, we observed that in the majority of cases the HRS cells expression was CD15 and CD30 positive and CD45 negative. Pax5 was very useful with its characteristic weak expression in neoplastic cells, particularly in cases where CD15 was too weak or even negative. On the other hand, a weak positivity for CD20 was observed in 18.75% of cases (12) and positivity for EBV LMP-1 in 36% of cases, more frequent in men, with a ratio of 2/1 versus women and in the Mixed Cellularity and Non-classifiable types, each with 33.3% of cases.

## DISCUSSION

The current study was performed based on the caseload of 5 years (2015 to 2019) of Classical Hodgkin Lymphoma in Edgardo Rebagliati Martins National Hospital of EsSalud (Social Security), the largest hospital in Peru. In the international literature, there are no publications regarding this group of neoplasms in our country.

One of the first articles by Peruvian authors dated

1966, published in the indexed journal *Cancer Research* by doctors Andrés Solidoro, César Guzmán and Alfonso Chang, and following the emblematic work of Dr. Pedro F. Albújar, with cases compiled from 2 national hospitals in the city of Trujillo, published in the *Cancer*. They are an inspiration for us who cultivate interest in research and despite the limited resources we have and little support of our authorities, we persist in our quest to learn more about our reality and make it known through our publications.

According to international literature, the majority of our cases correspond to the Nodular Sclerosing type (53.12%), whose diagnosis is suspected from the H-E stained biopsy evaluation, in which the presence of thick hyaline collagen bands describing nodules from the nodular capsule and the presence of lacunar cells and other HRS surrounded by a mixed inflammatory infiltrate characterized by mature lymphocytes, histocytes, plasma cells and eosinophils which complete the cellular composition of Classical Hodgkin Lymphoma (Figure 1).



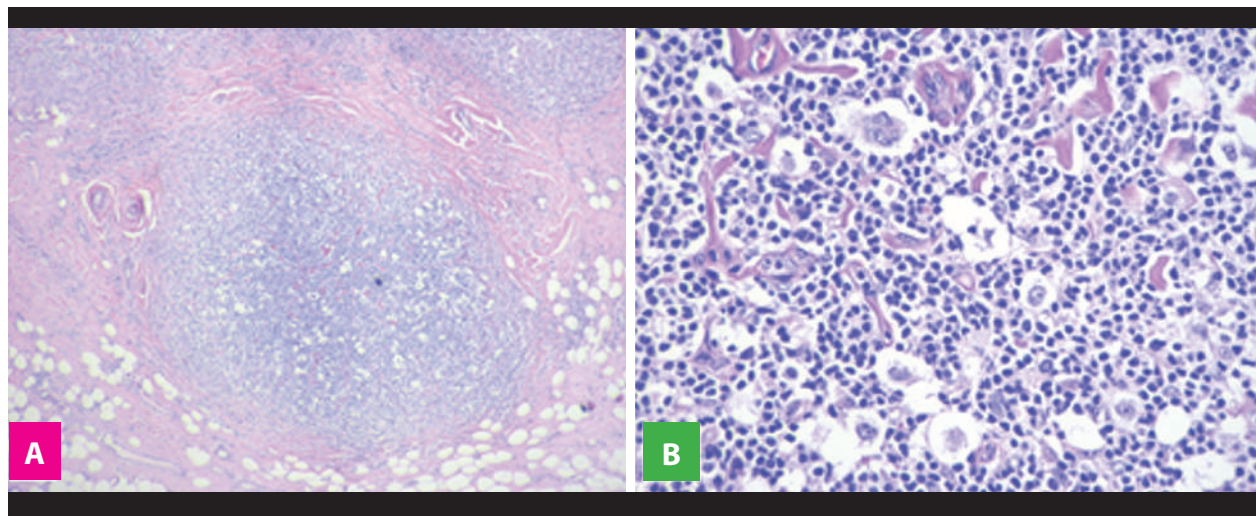

**Figure 1.** Nodular Sclerosing Type. A. Dense hyaline collagen bands and nodular pattern. B. Lacunar cells and mixed inflammatory surroundings.

Traditionally, NS was graded as NS1 and NS2 based on established histological criteria by Mac Lennan et al. in 1989, with grade 2 related to the majority of neoplastic cells, creating a syncytial pattern, associated with necrosis foci and eosinophilic micro abscesses. Currently this grading is not necessary, however, in advanced cases there has been certain relation with an unfavorable prognosis<sup>(15)</sup>. It is important to emphasize that the initial CHL diagnosis should be performed in an adequate sample, for which fine needle aspiration and core biopsies are not recommended, given that the architecture is a very important criteria in order to establish an adequate diagnosis, lymph node excisional biopsies are recommended<sup>(7)</sup>. In recent years, pathologists receive smaller samples each time which hinders our diagnosis and often prevents the classification of neoplasms. In the current work, the majority of the samples studied correspond to incisional and core biopsies, which prevents their adequate classification, creating an elevated number of cases (17) in the non-classifiable category.

Mixed Cellularity and Lymphocyte-Depleted were the following in frequency, with 8 and 3 cases, respectively, both types shared certain clinical characteristics and the association with EBV in the

majority of cases. However, from a morphological point of view, MC has a great number of reactive inflammatory cells and few HRS cells, same that show a classical morphology, while in LD the cellular component is more fibro histiocytic and numerous HRS cells exist, many of which are pleomorphic. The Lymphocyte-Richtype is the less frequent type, 2 cases in our series and, unlike the others, present a cellular component mainly made up of mature lymphocytes, some plasma cells and basically no eosinophiles. The differential diagnosis of this type is fundamentally with Nodular Lymphocyte-Predominant Hodgkin Lymphoma, however, the phenotypic expression of HRS neoplastic cells confirm the diagnosis. In the majority of our cases, according to the international literature, the HRS cells were CD30 positive, with the typical Golgi pattern and/or membrane and for Pax5 they had a weak nuclear positivity. CD15 was positive with less intensity and some cases only with a Golgi pattern. CD20 was usually considered as negative in this lymphoma group, however, in recent years a weak positivity in HRS cells has been reported, with greater frequency in the LR type compared to other CHL types<sup>11</sup>. CD45 is a very useful marker in the CHL diagnosis, since the negativity in HRS cells allows them to be differentiated from its imitators (Fig 2).



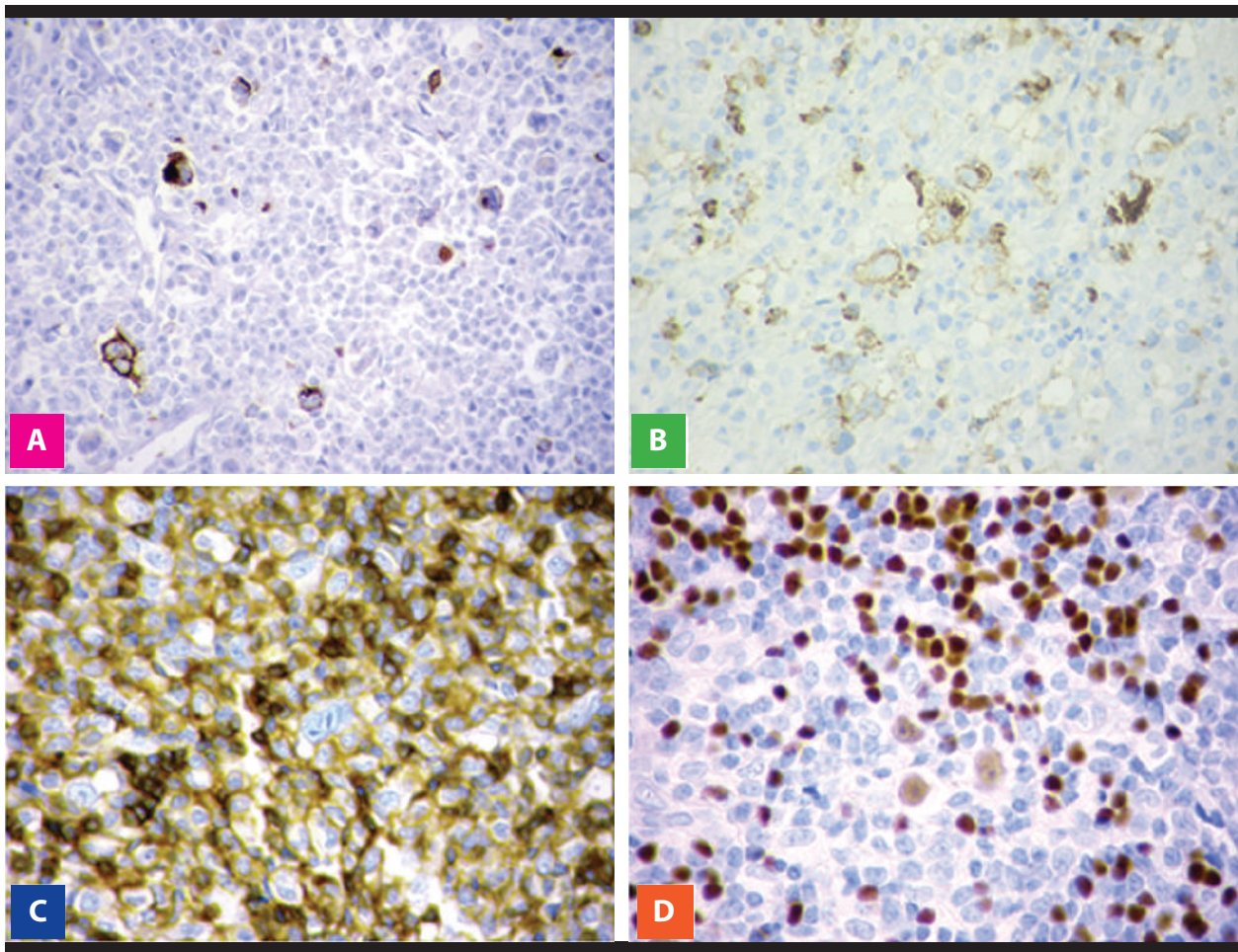

**Figure 2.** Immunohistochemical expression of HRS cells A. CD15 B. CD30 C. CD45 D. PAX5

Nevertheless, given that many types of lymphomas present neoplastic cells similar to HRS cells, it is usually necessary to expand the immunohistochemical panel with B and T lineage antibodies. On the other hand, it is important to emphasize that the anatomopathological diagnosis is an integrated diagnosis, in which we analyze each patient's case from the clinical history, therefore it is necessary to count on complete information in each case. In our country, for example, there are lymphomas associated to endemic viruses in certain regions, such as EBV and HTLV-1, therefore, if we do not count on that information, we cannot establish an adequate correlation. Establishing multidisciplinary task force teams are becoming ever more necessary to standardize criteria and move forward in the same direction.

## CONCLUSION

Classical Hodgkin Lymphoma is a lymphohematopoietic neoplasm with defined clinical, histological and phenotypic characteristics. It is more common in men between the ages of 41 and 50. Good clinical information and a good biopsy, preferably excisional, are required for an adequate diagnosis. The Nodular Sclerosing type is the most frequent and the Lymphocyte-Rich type is the less frequent. EBV was present in 36% of the cases, however the detection was by immunohistochemistry with a non-optimal sensitivity. Later studies with in-situ hybridization techniques for EBV will be necessary in order to establish a real relation in this group of lymphomas.





**Authorship contributions:** The authors participated in the structuring of concepts, project design, data collection and interpretation, analysis of results, and manuscript preparation.

**Financing:** Self-financed.

**Interest conflict:** The authors declare that they have

no conflict of interest in the publication of the article.

**Received:** April 01, 2021

**Approved:** May 17, 2021

**Correspondence:** María del Pilar Quiñones Avila

**Address:** Hospital Nacional Edgardo Rebalgliati Martins, Jr. Edgardo Rebalgliati 490. Jesus María.

**Telephone:** (01) 2654901


**Email:** mpilarquinones@gmail.com

## BIBLIOGRAPHIC REFERENCES


1. Swerdlow SH, Campo E, Harris NL, et al, eds. World Health Organization Classification of Tumours of Haematopoietic and Lymphoid Tissues. Revised 4th ed. Lyon, France: IARC; 2017.
2. Diehl V, Thomas RK, Re D. Part II: Hodgkin's lymphoma – diagnosis and treatment. *Lancet Oncol* 2004; 5:19-26. doi: 10.1016/s1470-2045(03)01320-2.
3. American Registry of Pathology Expert Opinions: Immunohistochemical evaluation of classical Hodgkin Lymphoma. Malley DP, Dogan A, Fedoriw Y, Medeiros LJ, Ok CY, Salama ME. *Ann Diagn Pathol*. 2019 Apr;39:105-110. doi:10.1016/j.anndiagpath.2019.02.001.
4. Hu E, Hufford S, Lukes R, et al. Third –World Hodgkin's Disease at Los Angeles County University of Southern California Medical Center. *J Clin Oncol* 1988; 6(8): 1285-1292. doi: 10.1200/JCO.1988.6.8.1285.
5. JM Perez-Zuñiga, Carolina Aguilar Andrade, Jose Luis Alvarez-Vera, et al. Hodgkin's Lymphoma. *Rev Hematol Mex*. 2019 abril-junio; 20(2):124 – 130. doi:10.24245/rhematol.v20i2.3101
6. Margaretha GM Roemer, Ranjana H Advani et al. PD-L1 and PD-L2 Genetic Alterations define Classical Hodgkin Lymphoma and predict outcome. *J. Clin Oncol*. 2016 Aug 10; 34(23):2690-7. doi: 10.1200/JCO.2016.66.4482.
7. Hao-Wei Wang, Jayalakshmi P. Balakrishna, Stefania Pittaluga, and Elaine S. Jaffe. Diagnosis of Hodgkin lymphoma in the modern era. *Br J Haematol* 2019 Jan;184(1):45-59. doi: 10.1111/bjh.15614
8. Higgins RA, Blankenship JE, Kinney MC. Application of immunohistochemistry in the diagnosis of non-Hodgkin and Hodgkin lymphoma. *Arch Pathol Lab Med* 2008;132:441-61. doi: 10.1043/1543-2165(2008)132[441:AOIITD]2.0.CO;2
9. Fraga M, Forteza J. Diagnosis of Hodgkin's disease; an update of histological and immunophenotypical features. *Histol Histopathol* 2007;22:923-35. doi: 10.14670/HH-22.923.
10. César Lara-Torres, Carlos Ortiz-Hidalgo. Diagnóstico histopatológico e inmunohistoquímico del Linfoma de Hodgkin y su diagnóstico diferencial. *Patol Rev Latinoam* 2009;47(1):35-45.
11. Nam-Cha, S.H., Montes-Moreno, S., Salcedo, M.T. San Juan, J., Garcia, J.F. & Piris, M.A. Lymphocyte-rich classical Hodgkin's lymphoma: distinctive tumor and microenvironment markers. *Mod Pathol*. 2009 Aug;22(8):1006-15. doi: 10.1038/modpathol.2009.54.
12. Rosai J. *Rosai and Ackerman's Surgical Pathology*. 10th ed. Philadelphia: Mosby, 2011; 1807-19.
13. Kuppers R. The biology of Hodgkin's lymphoma. *Nat Rev Cancer* 2009;9:15-27.
14. Kwan A, Chadwick N, Hancock B. Improving survival of patients with Hodgkin lymphoma over 4 decades: Experience of the British National Lymphoma Investigation (BNLI) with 6834 patients. *Clin Lymphoma Myeloma Leuk* 2017;17:108-19. doi: 10.1016/j.clml.2016.11.004
15. Sethi T, Nguyen V, Li S, et al. Differences in outcome of patients with syncytial variant Hodgkin lymphoma compared with typical nodular sclerosis Hodgkin lymphoma. *Ther Adv Hematol* 2017;8: 13-20. doi: 10.1177/2040620716676256

ORIGINAL PAPER


Indexed in:




[http://www.scielo.org/pe/scielo.php?script=sci\\_serial&pid=2308-0531&lng=es&nrm=iso](http://www.scielo.org/pe/scielo.php?script=sci_serial&pid=2308-0531&lng=es&nrm=iso)



<https://network.bepress.com/>



<https://doaj.org/>



<http://lilacs.bvsalud.org/es/2017/07/10/revistas-indizadas-en-lilacs/>

